

The Expression of Chromogranin A, Synaptophysin and Ki67 in Detecting Neuroendocrine Neoplasma at High Grade Colorectal Adenocarcinoma

by Upik Anderiani Miskad

Submission date: 12-Jan-2022 08:53PM (UTC+0700)

Submission ID: 1740588570

File name: oamjms-NET_1.pdf (3.77M)

Word count: 4357

Character count: 23658

and immunohistochemistry. Patients diagnosed with NEN will be explicitly treated that is different from the regimen for other gastrointestinal malignancies such as adenocarcinoma [12]. Based on this, the researchers intended to conduct a study on the expression of chromogranin A and synaptophysin in detecting neuroendocrine neoplasms in high-grade colorectal adenocarcinoma. This research has never been done in Makassar before.

22

Materials and Methods

This study was a descriptive study, in which 70 samples of high-grade colorectal adenocarcinoma were collected from the Anatomical Pathology Laboratory, Universitas Hasanuddin Hospital, Makassar, RSUP DR. Wahidin Sudirohusodo, and Makassar Pathology Diagnostic Center for the period of January 2015 to December 2019. They were diagnosed histopathologically based on H&E stain. The collected samples that met the inclusion criteria were paraffin block/slide originating from colon and/or rectum tissue taken by biopsy or resection and diagnosed histopathologically with an H&E stain as high-grade colorectal adenocarcinoma then re-evaluated by two pathologists and investigators for a definite diagnosis of a high-grade colorectal adenocarcinoma and assessed the growth pattern and cytomorphology of the tumor cells. This research has been approved by the Ethics Committee of the Faculty of Medicine, Universitas Hasanuddin.

Examination of hematoxylin and eosin

HE staining method was modified from standardized hematoxylin and eosin method for tissue staining [13]. The collected paraffinized tissue blocks were cut with a 4 µm thick microtome, put into a water bath, and placed on a polysilane slide. The tissue slides were deparaffinized with xylol for 5 minutes and rehydrated with 95% and 70% alcohol. The next step was to rinse the slides with tap water before soaked them in the Hematoxylyn Mayer solution. The slides must be rinsed again until the slides turn blue. The slides were gradually immersed with 1% Eosin solution for 5 minutes, in 70% and 95% alcohol for 2-5 minutes. Then, the slides were soaked in carbol xylol and xylene solution for 2-5 minutes. Finally, the slides were drained and covered with mounting agents and cover glass.

Examination of IHC expression of chromogranin A, synaptophysin and Ki67

Immunohistochemical staining (IHC) was performed to observe and determine the expression of chromogranin A, synaptophysin and Ki67. It was evaluated using paraffin blocks containing tumor tissue that had been cut and placed on glass slides. The tissue sections on

glass slides were deparaffinized with xylene and hydrated in graded diluted alcohol. The immunohistochemical assay was done by using the standard avidin-biotin-peroxidase complex (ABC) method [14]. The unstained slides were incubated with peroxidation-1 for 5 mins at room temperature, followed by the ABC procedure. The immunohistochemical assay used rabbit monoclonal antibody chromogranin A (Medyasis, clone MD87R) with 1:50 dilution, synaptophysin (Medyasis, clone EP158, RTU) and anti-Ki67 (Synthetic, done Polyclonal, RTU). The results of the immunohistochemical examination were evaluated using a light microscope with a double-blind method by two pathologists and researchers that were judged positive if the cytoplasm of tumor cells stains brown for chromogranin A and synaptophysin staining and brown in the nucleus of tumor cells for Ki67 staining. They were reassessment of growth patterns and cytomorphology of tumor cells.

Statistical analysis

From the results obtained, all data were recorded and grouped based on the purpose and type of data to be analyzed using univariate analysis. Univariate analysis was performed to describe the characteristics of the primary data in the form of IHC profile data of chromogranin A, synaptophysin and Ki67.

Results

Samples characteristics

After the use of immunohistochemistry to assess the expression of chromogranin A, synaptophysin, and Ki67 to assess the neuroendocrine differentiation, sixty-two samples (88.6%) were diagnosed with high-grade colorectal adenocarcinoma, and 8 (11.4%) were NEN from the total 70 samples.

Table 1 describes the clinical parameter associated with NENs.

Of the 8 patients diagnosed with NEN, 63% were male and 37% were female. Regarding age distribution, 63% were 50 years old and older and 37% were younger than 50 years old. The most common symptom (about 62.5%) was bloody stools. Other symptoms include a lump in the stomach, intestinal disorders, weight loss, abdominal pain, nausea, vomiting, and pain in the anus - about 12.5% for each symptom. Based on the tumor's location, the majority of neuroendocrine neoplasms were found in the rectum, about 75% and only 25% were in the transverse colon area. All of the tumor sizes were >2 cm in size, with the largest size 10x8 cm and the smallest 3x2 cm. The most common tumor growth patterns found were glandular and undifferentiated patterns - about 37.5%

Table 1: Clinical characteristics of the eight cases of neuroendocrine neoplasms found in the study

Clinical characteristics	n = 8	%
Gender		
Males	5	63
Females	3	37
Age (years)		
≥ 50	5	63
< 50	3	37
Clinical Symptoms		
Bloody stool	5	62.5
Lump in stomach	1	12.5
Defecation disorders, weight loss, abdominal pain, nausea and vomiting	1	12.5
Pain at the anus	1	12.5
Location		
Rectum	6	75
Transverse colon	2	25
Tumor Size (cm)		
< 2	0	0
> 2	8	100
Growth Pattern		
Glandular	3	37.5
Undifferentiated	3	37.5
Insular	1	12.5
Trabecular	1	12.5
Cytomorphological Pattern		
Large Cell	5	62.5
Classic	2	25
Non-classic	1	12.5
Diagnosis		
NET G1	1	12.5
NET G2	1	12.5
NET G3	1	12.5
LCNEC	5	62.5

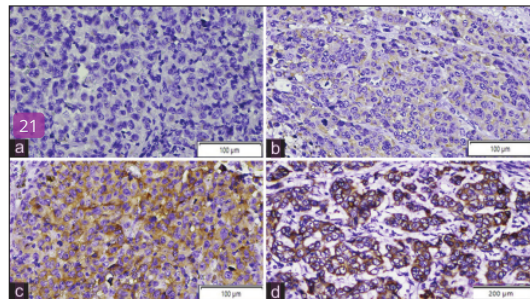

Figure 1: Intensity of Chromogranin A expression immunohistochemically. (a) Negative (0 point), (b) Weak (1 point), (c) Intermediate (2 point), (d) Strong staining (3 point) (Obj. ×40)

for each pattern, then insular and trabecular patterns - about 12.5% for each pattern. The most frequent cytomorphological features were NEN with large cell nuclei with 62.5%, followed by classical nuclei with 25.0%, and non-classical nuclei with 12.5%.

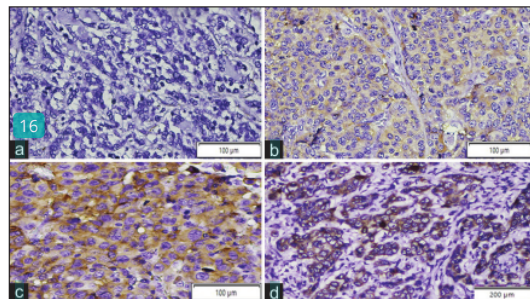

Figure 2: Intensity of synaptophysin expression immunohistochemically. (a) Negative (0 point), (b) Weak (1 point), (c) Intermediate (2 point), (d) Strong staining (3 point) (Obj. ×40)

IHC analysis of chromogranin A, synaptophysin and Ki67

Figures 1 and 2 show the intensity of chromogranin A and synaptophysin expression as they stained brown in the cytoplasm of tumor cells. The intensity was categorized in negative, weak, intermediate and strong staining with 0-3 point. Meanwhile, Figures 3 and 4 show the positivity of chromogranin A and synaptophysin expression in NEN. Figure 5 show the expression of Ki67 in a sample of neuroendocrine neoplasms. The growth pattern and the cytomorphology of tumor cells in the neuroendocrine neoplasm samples with Hematoxylin – Eosin staining is shown in Figures 6 and 7.

The Ki67 proliferation index value is determined by counting at least 500 cells in the regions of the highest labeling (hot-spot) which are identified at scanning/microscope magnification [5].

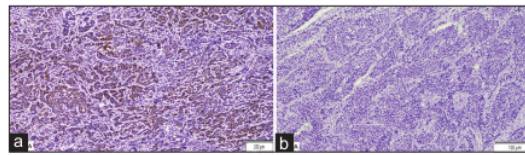

Figure 3: Expression of chromogranin A immunohistochemically (Obj. ×40) (a) Positive (b) Negative

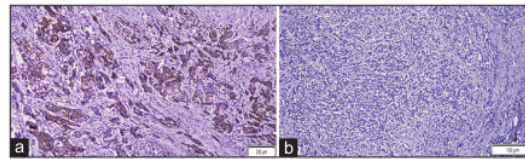

Figure 4: Expression of synaptophysin immunohistochemically (Obj. ×40) (a) Positive (b) Negative

From the results of this study, all cases of NEN showed positive expression for chromogranin A, synaptophysin and Ki67. Six from eight (75%) of the samples diagnosed with NEN were high-grade tumors and the rest were low and intermediate tumors. The grading of the tumors was based on the mitosis and Ki67 criteria that were shown in Table 2. The high-grade tumor also have higher mitotic activity (> 20) compared the low grade tumor (< 20). Table 3 shows the classification and grading of neuroendocrine neoplasms that associated with the sample characteristics.

Discussion

The data on the characteristics of the sample showed that the incidence of NEN was most common in males, especially in the diagnosis of LCNEC with a median age of 51 years. This study is in accordance with previous studies that the incidence of NEN in the gastrointestinal tract is more common in males than females [15]. NEN most often occurs at the age of

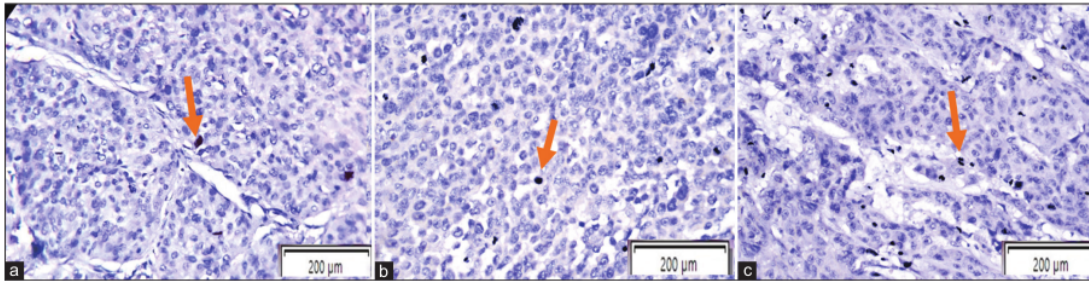

Figure 5: Percentage of Ki67 expression immunohistochemically (Obj. $\times 40$) (a) Ki67 $<3\%$ (b) Ki67 3–20% (c) Ki67 $>20\%$. Arrow: Positively stained

50 years which is also the most common in LCNEC diagnoses; this is in accordance with the statement that the incidence of NEN often occurs in the fifth to the seventh decade due to the non-progressive nature of NET growth so that after it enlarges and causes atypical symptoms, cases are often diagnosed when patients are over 50 years old [16].

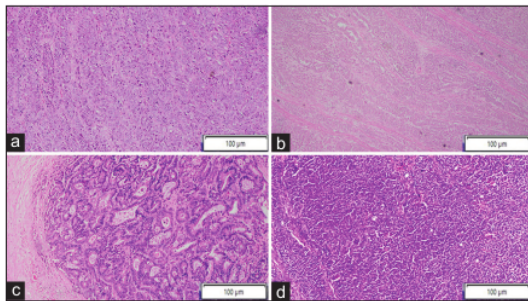

Figure 6: Growth pattern of NEN. (a) Insular, (b) Trabecular, (c) Glandular, (d) Undifferentiated (H&E stain, Obj. $\times 10$)

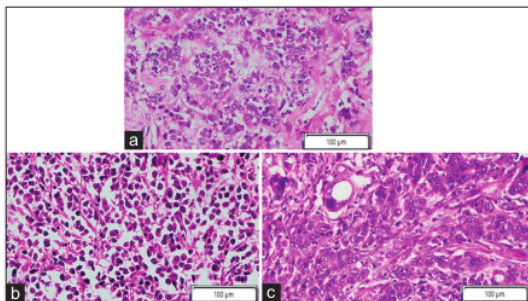

Figure 7: Cytomorphology of NEN. (a) Classic, (b) Non-classic, (c) Large cell (H&E stain, Obj. $\times 40$)

Based on clinical symptoms, the most frequent symptom was bloody stools that were usually found in LCNEC followed by a lump in the abdomen, bowel obstruction, weight loss, abdominal pain, nausea and vomiting and rectal pain. These symptoms are associated with non-functional neuroendocrine tumors that are not caused by hormones but due to the tumor progression. Bloody stool and painful bowel movements are usually the results of mechanical trauma associated with the passage of solid feces

over the tumor surface. The indolent nature of NET causes many patients to be asymptomatic in the early stages or present with only vague symptoms and the most common symptoms are abdominal pain, weight loss, as well as gastrointestinal obstruction such as constipation and bloody stools [16], [17], [12].

The location of the tumor in this study indicated that the rectum was the most frequent site of LCNEC followed by the transverse colon. Colorectal cancer mainly occurs on the left side of rectum [5]. NEN was found more often in the rectum (94.5%) than in the colon (3.9%) and appendix (1.6%) [18]. All tumor sizes in this study were >2 cm surgically obtained. These results are in contrast to previous studies where NEN tumors in the rectum were smaller and usually detected as small submucosal polypoid nodules on endoscopy. More than half were <1.0 cm in diameter, and only about 7% were >2 cm. The size of the NEN tumor mass in the large intestine was larger than in the small intestine, appendix, and rectum, with a reported average size of 4.9 cm [5]. In addition, other studies have also shown that the symptoms of colorectal NEN are non-specific so that clinically patients experience delays in diagnosis and are often misdiagnosed, which results in patients presenting with tumors that are >2 cm in size with advanced stages even metastases [19], [20], [21].

The most common pattern in NEN diagnosis in this study was the glandular pattern and the undifferentiated pattern with a large cell type nucleus that was difficult to distinguish from adenocarcinoma by relying solely on HE staining. According to Takizawa, NEN can have a morphological picture similar to high-grade adenocarcinoma because both originate from the epithelium and the location is also the same, namely colorectal. It is suspected that they have the same genetic mutation, namely in RB1, TP53, APC, KRAS, PIK3CA, BRAF [8], [22], so that immunohistochemical examination with neuroendocrine markers is very important and crucial to establish the diagnosis.

After performing an immunohistochemical analysis to differentiate from adenocarcinoma, the diagnosis of NEN was obtained, with the most growth patterns being glandular and undifferentiated patterns. Glandular growth patterns were found in

Table 2: Diagnosis and grading of neuroendocrine neoplasms

No	Chromogranin A	Synaptophysin	Mitosis (/10LPB)	Ki67 (%)	Diagnosis	Grading
1	Positive	Positive	< 2	< 3	NET G1	Low
2	Positive	Positive	> 20	> 20	LCNEC	High
3	Positive	Positive	> 20	> 20	LCNEC	High
4	Positive	Positive	> 20	> 20	NET G3	High
5	Positive	Positive	> 20	> 20	LCNEC	High
6	Positive	Positive	> 20	> 20	LCNEC	High
7	Positive	Positive	> 20	> 20	LCNEC	High
8	Positive	Positive	2-20	3-20	NET G2	Intermediate

Table 3: Classification and grading of neuroendocrine neoplasms associated with the sample characteristics (gender, age, clinical symptoms and location)

Diagnosis	Gender		Age		Clinical Symptoms				Location	
	Males	Females	< 50 years old	≥ 50 years old	Lump in stomach	Bloody stool	Defecation disorders, weight loss, abdominal pain, nausea and vomiting	Pain at the anus	Transverse colon	Rectum
NET G1	1	0	0	1	0	0	0	1	0	1
	20%	0%	0%	20%	0%	0%	0%	100%	0%	16.7%
NET G2	1	0	0	1	1	0	0	0	0	1
	20%	0%	0%	20%	100%	0%	0%	0%	0%	16.7%
NET G3	1	0	0	1	0	1	0	0	0	1
	20%	0%	0%	20%	0%	20%	0%	0%	0%	16.7%
LCNEC	2	3	3	2	0	4	1	0	2	3
	40%	100%	100%	40%	0%	80%	100%	0%	100%	50.0%
Total	5	3	3	5	1	5	1	1	2	6
	100%	100%	100%	100%	100%	100%	100%	100%	100%	100%

Table 4: Classification and grading of neuroendocrine neoplasms associated with the sample characteristics (tumor size, growth pattern, and cytomorphological)

Diagnosis	Tumor size			Growth Pattern				Cytomorphological		
	<1 cm	1-2 cm	>2 cm	Insular	Trabecular	Glandular	Undifferentiated	Classic	Non classic	Large cell
NET G1)	0	0	1	1	0	0	0	0	1	0
	0%	0%	12.5%	100%	0%	0%	0%	0%	100%	0%
NET G2	0	0	1	0	0	0	1	1	0	0
	0%	0%	12.5%	0%	0%	0%	33.3%	50%	0%	0%
NET G3	0	0	1	0	0	1	0	1	0	0
	0%	0%	12.5%	0%	0%	33.3%	0%	50%	0%	0%
LCNEC	0	0	5	0	1	2	2	0	0	5
	0%	0%	62.5%	0%	100%	66.7%	66.7%	0%	0%	100%
Total	0	0	8	1	1	3	3	2	1	5
	0%	0%	100%	100%	100%	100%	100%	100%	100%	100%

NET G3 and LCNEC. Undifferentiated patterns were found in NETs G2 and LCNEC, whereas insular and trabecular patterns were found only in NETs G1 and LCNECs, respectively. In tumor cytology, the most common cytology was the large cell type nucleus, followed by classical and non-classical nuclei. The results of this study are in line with the pattern of tumor growth and tumor cytology which are often found wherein LCNEC cytology, tumor cells were seen with a round nucleus, moderate-severe pleomorphism, large size, real nucleus, and relatively large cytoplasm, while in classical NET cytology, the picture shows tumor cells with round nuclei, relatively small size, monotonous shape with salt and pepper chromatin and eosinophilic cytoplasm. Non-classical nuclear cytology provides an overview of tumor cells that can be spindle-nucleated and bizarre [12], [5]. Table 2 shows that 75% of the samples diagnosed with NEN were high-grade tumors, namely NET G3 and LCNEC; the rest were NET G1 and NET G2. This classification was made based on the Ki67 index and the number of mitoses in the histological material. Ki67 is one factor that influences the prognosis of the disease [10]. This is in accordance with the study that of the eight (8) samples, histopathologically NEN was a G3 NET, and NEC was

a high-grade malignant tumor characterized by all samples positive immunopositivity at Ki-67 >20%.

Based on the research that has been conducted in this study during the 2015-2019 period, from a total of 70 samples of high-grade colorectal adenocarcinoma, 8 cases (11.4%) were neuroendocrine neoplasms with a classification of 1 sample (1.4%) each of NET G1, NET G2, NET G3 and five (5) samples (7.1%) of LCNEC which can be seen in Table 1. The data obtained are in accordance with a previous study by Stewart in the United States [23] where the diagnosis of high-grade colorectal adenocarcinoma is not always pure as high-grade adenocarcinoma because it may be a NEN.

As a conclusion, the final diagnosis obtained from 8 samples diagnosed as NEN were NET G1, G2, and G3, with a percentage of 1.4% respectively and LCNEC with 7.1% based on chromogranin A, synaptophysin and Ki67 specific neuroendocrine markers.

References

1. Yusuf I, Pardamean B, Baurley JW, Budiarto A, Miskad UA, Lusikooy RE, *et al.* Genetic risk factors for colorectal cancer in

- multiethnic Indonesians. *Sci Rep.* 2021;11(1):1-9. <https://doi.org/10.1038/s41598-021-88805-4>
2. Kyriakopoulos G, Mavroudi V, Chatzellis E, Kaltsas GA, Alexandraki KI. Histopathological, immunohistochemical, genetic and molecular markers of neuroendocrine neoplasms. *Ann Transl Med.* 2018;6(12):252-2. <https://doi.org/10.21037/atm.2018.06.27>
PMid:30069454
 3. Herrera-Martínez AD, Hofland LJ, Gálvez Moreno MA, Castaño JP, De Herder WW, Feelders RA. Neuroendocrine neoplasms: Current and potential diagnostic, predictive and prognostic markers. *Endocr Relat Cancer.* 2019;26(3):R157-79. <https://doi.org/10.1530/Erc-18-0354>
PMid:30615596
 4. Bruera G, Giuliani A, Romano L, Chiominto A, Di Sibio A, Mastropietro S, et al. Poorly differentiated neuroendocrine rectal carcinoma with uncommon immune-histochemical features and clinical presentation with a subcutaneous metastasis, treated with first line intensive triplet chemotherapy plus bevacizumab FIr-B/FOx regimen: An exper. *BMC Cancer.* 2019;19(1):960. <https://doi.org/10.1186/s12885-019-6214-z>
PMid:31619203
 5. Rindi G, Komminoth P, Scoazec JY. olorectal neuroendocrine neoplasm. In: Nagtegaal ID, Arends MJ, Odze RD, editors. *WHO Classification of Tumours Digestive System Tumours.* 5th ed. Lyon: World Health Organization; 2019. p. 188-91.
 6. Miskad UA, Hamzah N, Cangara MH, Nelwan BJ, Masadah R, Wahid S. Programmed death-ligand 1 expression and tumor-infiltrating lymphocytes in colorectal adenocarcinoma. *Minerva Med.* 2020;111(4):337-43. <https://doi.org/10.23736/S0026-4806.20.06401-0>
PMid:33032394
 7. Chen Y, Liu F, Meng Q, Ma S. Is neuroendocrine differentiation a prognostic factor in poorly differentiated colorectal cancer? *World J Surg Oncol.* 2017;15(1):4-9. <https://doi.org/10.1186/s12957-017-1139-y>
PMid:28351413
 8. Kim JJ, Park SS, Lee TG, Lee HC, Lee SJ. Large cell neuroendocrine carcinoma of the colon with carcinomatosis peritonei. *Ann Coloproctol.* 2018;34(4):222-5. <https://doi.org/10.3393/ac.2018.02.27>
PMid:30048995
 9. Duan K, Mete O. Algorithmic approach to neuroendocrine tumors in targeted biopsies: Practical applications of immunohistochemical markers. *Cancer Cytopathol.* 2016;124(12):871-84. <https://doi.org/10.1002/cncy.21765>
PMid:27529763
 10. Oberg K, Couvelard A, Delle Fave G, Gross D, Grossman A, Jensen RT, et al. ENETS consensus guidelines for the standards of care in neuroendocrine tumors: Biochemical markers. *Neuroendocrinology.* 2017;105(3):201-11. <https://doi.org/10.1159/000472254>
PMid:28391265
 11. Marotta V, Zatelli MC, Sciammarella C, Ambrosio MR, Bondanelli M, Colao A, et al. Chromogranin a as circulating marker for diagnosis and management of neuroendocrine neoplasms: More flaws than fame. *Endocr Relat Cancer.* 2018;25(1):R11-29. <https://doi.org/10.1530/ERC-17-0269>
PMid:29066503
 12. Miskad UA, Krisnuhoni E, Handjari DR, Rahadiani N, Stephanie M. Gastroenteropancreatic neuroendocrine tumor (GEPNET): Perspektif penegakan diagnosis patologi anatomie. In: Rahadiani N, editor. *Gastroenteropancreatic Neuroendocrine Tumor (GEPNET): Perspektif Penegakan Diagnosis Patologi Anatomi.* Jakarta: (IAP), Perhimpunan Dokter Spesialis Patologi anatomi; 2019. p. 1-57.
 13. Feldman AT, Wolfe D. Tissue processing and hematoxylin and eosin staining. *Methods Mol Biol.* 2014;1180:31-43. https://doi.org/10.1007/978-1-4939-1050-2_3
PMid:25015141
 14. Bratthauer GL. The avidin-biotin complex (ABC) method and other avidin-biotinbindingmethods. *Methods Mol Biol.* 2010;588:257-70. https://doi.org/10.1007/978-1-59745-324-0_26
PMid:20012837
 15. Mahayasa M, Wibowo PS. Tumor neuroendokrin: Kasus serial di RSUD Dr. Soetomo. *JBN.* 2018;2(1):28. <https://doi.org/10.24843/JBN.2018.v02.i01.p05>
 16. Amber Cockburn TAR. Gastrointestinal Neuroendocrine Lesions. In: Noffsinger A, editor. *Fenoglio-Preiser's Gastrointestinal Pathology.* 4th ed. Philadelphia, PA: Wolters Kluwer; 2017. p. 3354-433.
 17. Amoroso M, Papagni V, Picciariello A, Pinto VL, Abbicco DD, Margari A. CASE REPORT-OPEN ACCESS international journal of surgery case reports intestinal occlusion by stenotic neuroendocrine tumours of left colon and concomitant association with small bowel gastrointestinal stromal tumours: A case report. *Int J Surg Case Rep.* 2018;53:182-5. <https://doi.org/10.1016/j.ijscr.2018.10.034>
 18. Kojima M, Ikeda K, Saito N, Sakuyama N, Koushi K, Kawano S, et al. Neuroendocrine tumors of the large intestine: Clinicopathological features and predictive factors of lymph node metastasis. *Front Oncol.* 2016;6:173. <https://doi.org/10.3389/fonc.2016.0017>
PMid:27486567
 19. Al-Risi ES, Al-Essry FS, Mula-Abad WA. Chromogranin A as a biochemical marker for neuroendocrine tumors: A single center experience at Royal Hospital, Oman. *Oman Med J.* 2017;32(5):365-70. <https://doi.org/10.5001/omj.2017.71>
 20. Gut P, Czarnywojtek A, Fischbach J, Baczyk M, Ziemnicka K, Wrotkowska E, et al. Chromogranin A-unspecific neuroendocrine marker. Clinical utility and potential diagnostic pitfalls. *Arch Med Sci.* 2016;12(1):1-9. <https://doi.org/10.5114/aoms.2016.57577>
 21. Crabtree JS, Miele L. Neuroendocrine tumors: Current therapies, notch signaling, and cancer stem cells. *J Cancer Metastasis Treat.* 2016;2(8):279. <https://doi.org/10.20517/2394-4722.2016.30>
 22. Lee SM, Sung CO. Comprehensive analysis of mutational and clinicopathologic characteristics of poorly differentiated colorectal neuroendocrine carcinomas. *Sci Rep.* 2021;11(1):1-11. <https://doi.org/10.1038/s41598-021-85593-9>
 23. Stewart SL, Wike JM, Kato I, Lewis DR, Michaud F. A population-based study of colorectal cancer histology in the United States, 1998-2001. *Cancer.* 2006;107 Suppl 1:1128-41. <https://doi.org/10.1002/cncr.22010>
PMid:16802325

The Expression of Chromogranin A, Syanptophysin and Ki67 in Detecting Neuroendocrine Neoplasma at High Grade Colorectal Adenocarcinoma

ORIGINALITY REPORT

14%

SIMILARITY INDEX

11%

INTERNET SOURCES

10%

PUBLICATIONS

5%

STUDENT PAPERS

PRIMARY SOURCES

1	ebin.pub Internet Source	2%
2	bedah.fk.uns.ac.id Internet Source	1%
3	gssrr.org Internet Source	1%
4	Submitted to Udayana University Student Paper	1%
5	journals.lww.com Internet Source	1%
6	Amir Juliansyah, Septiman Rahman, Indra Indra, Berti Nelwan, Prihantono Prihantono. "Association of ER α -36 expression with the de novo resistance of tamoxifen in ER-positive breast cancer", Breast Disease, 2021 Publication	1%
7	"The International Society for Biological and Environmental Repositories Presents	1%

Abstracts from Its Annual Meeting Due North:
Aligning Biobanking Practice with Evolving
Evidence and Innovation May 9–12, 2017
Toronto, Canada", Biopreservation and
Biobanking, 2017

Publication

8

Rizka Ramadhani Ruray, Khairuddin Djawad,
Airin Nuridin. "Nevus Lipomatosus Cutaneous
Superficialis with a Histopathological
Appearance Resembling Sclerotic Fibroma: A
Rare Case Report", Open Access Macedonian
Journal of Medical Sciences, 2021

Publication

1 %

9

revistagastroenterologiamexico.org

Internet Source

1 %

10

www.mdpi.com

Internet Source

1 %

11

www.wjgnet.com

Internet Source

<1 %

12

"The Spectrum of Neuroendocrine Neoplasia",
Springer Science and Business Media LLC,
2021

Publication

<1 %

13

Consolato M. Sergi. "Pathology of Childhood
and Adolescence", Springer Science and
Business Media LLC, 2020

Publication

<1 %

14 Musjaya Guli, Sri Winarsih, Wisnu Barlianto, Oski Illiandri, S. P. Sumarno. "Mechanism of Lactobacillus reuteri Probiotic in Increasing Intestinal Mucosal Immune System", Open Access Macedonian Journal of Medical Sciences, 2021
Publication <1 %

15 www.thieme-connect.com
Internet Source <1 %

16 Klaire Exarchou, Nathan Howes, David Mark Pritchard. "Systematic review: management of localised low-grade upper gastrointestinal neuroendocrine tumours", Alimentary Pharmacology & Therapeutics, 2020
Publication <1 %

17 Essam Ayad, Ahmed Naeem Eesa, Rabab Radi, Lubna Omer El Farouk Abdel-Salam. "Expression of "Connexin 43" in Colorectal Carcinomas: Histopathological and Immunohistochemical Study", Open Access Macedonian Journal of Medical Sciences, 2020
Publication <1 %

18 repository.akfarsurabaya.ac.id
Internet Source <1 %

19 d-nb.info
Internet Source <1 %

20 "Neuroendocrine Neoplasia Management", Springer Science and Business Media LLC, 2021
Publication <1 %

21 D. Frankel, A. Robaglia-Schlupp, P. Roll, E. Kaspi. "Morphology quiz: Mediastinal adenopathy cytology from endobronchial ultrasound transbronchial aspiration (EBUS-TBNA)", Cytopathology, 2017
Publication <1 %

22 e-ce.org
Internet Source <1 %

23 www.isrec.isb-sib.ch
Internet Source <1 %

24 Katerina Zakka, Rebecca Nagy, Leylah Drusbosky, Mehmet Akce et al. "Blood-based next-generation sequencing analysis of neuroendocrine neoplasms", Oncotarget, 2020
Publication <1 %

25 "Neuroendocrine Tumors", Springer Science and Business Media LLC, 2021
Publication <1 %

26 J Kleijnen, P Knipschild, G ter Riet. "Clinical trials of homoeopathy.", BMJ, 1991
Publication <1 %

Exclude quotes On

Exclude matches < 5 words

Exclude bibliography On